

Case report

Right procedure, wrong organ, an unusual case report of aortic trauma in a multiple injured patient

Aristotelis P Mitsos¹*, Jonathan Chantler², Evangelos Konstantinou³, Theofanis Fotis⁴, Ekaterini Lambrinou⁵, Ramon Uberoi⁶, Richard Stacey⁷ and James V Byrne¹

Addresses: ¹Department of Neuroradiology, West Wing, John Radcliffe Hospital, Headley Way, Headington, Oxford, OX3 9DU, UK, ²Department of Anaesthesiology, West Wing, John Radcliffe Hospital, Headley Way, Headington, Oxford, OX3 9DU, UK, ³Evgenidion University Hospital Department of Nurse Anaesthesiology, National and Kapodistrian University of Athens, Faculty of Nursing, Athens, Greece, ⁴Vascular Surgery Department, 251 Hellenic Air Force Hospital, ⁵Nursing Department, School of Health Sciences, Cyprus University of Technology and ^{6,7}Department of Cardiology and Neurosurgery West Wing, John Radcliffe Hospital, Headley Way, Headington, Oxford, OX3 9DU, UK

Email: APM* - aristotelis.mitsos@wolfson-oxford.com; JC - jonathan.chantler@orh.nhs.uk; EK - ekonstan@yahoo.com; TF - thfotis@nurs.uoa.gr; EL - ekaterini.lambrinou@cut.ac.cy; RU - ramon.uberoi@orh.nhs.uk; RS - richard.stacey@orh.nhs.uk; JVB - james.byrne@nds.ox.ac.uk

* Corresponding author

Published: 5 June 2009

Cases Journal 2009, 2:6795 doi: 10.4076/1757-1626-2-6795

This article is available from: http://casesjournal.com/casesjournal/article/view/6795

© 2009 Mitsos et al; licensee Cases Network Ltd.

This is an Open Access article distributed under the terms of the Creative Commons Attribution License (<u>http://creativecommons.org/licenses/by/3.0</u>), which permits unrestricted use, distribution, and reproduction in any medium, provided the original work is properly cited.

Abstract

Blunt traumatic injury and acute dissection of thoracic aorta is increasing in incidence in seriously multi-trauma patients, remaining highly lethal. Early identification and repair is the key to a successful outcome. We report an unusual case of a 62-year-old man involved in a motor vehicle accident after subarachnoid hemorrhage due to an intracranial artery aneurysm rupture. The post-traumatic aorta dissection was overlooked during the initial evaluation and was found incidentally later during an attempt for endovascular treatment of the intracranial aneurysm. The pitfalls in the diagnostic approach of this patient are discussed and the paramount importance of the correct interpretation of all the available clinical and investigational findings in multiple injured patients are highlighted.

Introduction

Multiply-injured patients are always a diagnostic and therapeutic clinical challenge. Only a very careful study and interpretation of the trauma history and conditions, the clinical presentation and examination and the appropriate radiological investigation will identify all the related injuries [1]. Such interpretation will offer the key to the correct diagnosis and will also dictate the priorities in the treatment strategy.

Case presentation

Received: 2 September 2008 Accepted: 30 March 2009

A 62-year-old, white, Caucasian, British-origin, male lorry driver was admitted to the hospital late on a Friday night after an unwitnessed single vehicle road accident. His lorry was by the side of the road and he was found unconscious in the vehicle and immediately transferred to the local District General Hospital. On admission, he had already fully recovered, being alert and orientated but he had no recollection of the accident. He was haemodynamically stable, with normal vital signs and no neurological deficit. He complained only at a moderate headache. Physical examination has revealed a bruise on the upper part of his left anterior chest wall, left shoulder and forehead. The rest of the examination was entirely normal. The radiological investigation that followed included cervical spine and left arm X-rays in which no fracture was noted. A mobile AP chest X-ray was also done on admission, in which it was demonstrated a dilated aortic arch (Figure 1). A subarachnoid hemorrhage was found on a moderate quality brain CT-scan (Figure 2A), which was attributed to traumatic brain injury and the patient was transferred to the regional Neurosurgical centre as a post-traumatic subarachnoid hemorrhage for observation. During the next two days, the patient was well without any neurological defect and he has been gradually mobilized without any major complaint. On Monday however, brain CT interpretation by a more senior member of the medical staff suggested that this may not be a post-traumatic but rather an aneurismal subarachnoid hemorrhage (SAH). A CT angiogram confirmed that his SAH was of aneurismal origin, due to the rupture of an anterior communicating artery (Acom) aneurysm (Figure 2B) which was the actual reason for his accident. As the patient was neurologically intact and stable, an embolisation procedure for endovascular treatment of this aneurysm was decided for the following day (day 5 since the SAH event). Under general anesthesia, the right common femoral artery was punctured and a 6F appropriate vascular sheath was placed following our protocol for endovascular procedures. During the first attempt to catheterize the aortic arch for the standard preembolisation angiogram, an unusual dilatation of the

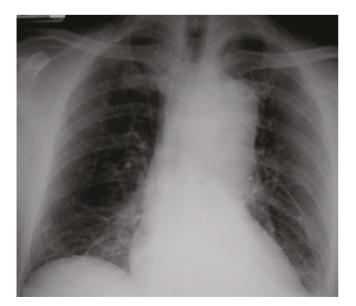

Figure 1. AP chest X-ray on admission.

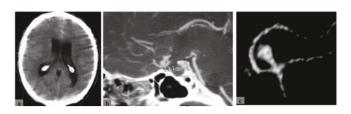

Figure 2. Brain CT scan on admission **(A)**. CT angiogram revealed an anterior communicating aneurysm measuring 3.7 x 5 mm **(B arrow, C)**.

thoracic descending aorta was noted, just distal to the origin of the left subclavian artery. The combination of these findings with the bruise in the upper left chest, made us suspicious of an aortic injury. The embolisation procedure was abandoned and an aortogram revealed an aortic dissection just distal to the left subclavian origin (Figure 3). The patient was woken up and a chest CT followed, which confirmed the diagnosis of a post-traumatic dissection of the descending aorta. Subsequently, he was transferred to the cardio-thoracic unit and an aortic stent was successfully deployed for endovascular repair of the dissection (Figure 4). He had an uneventful recovery and two weeks later, endovascular treatment of his Acom aneurysm was performed with platinum coils (Figure 5A,B). At the same time, a posttraumatic dissection aneurysm of the right common carotid artery (CCA) at its cervical segment was also found (Figure 5C). This was clinically silent, treated conservatively at that stage [3] and the patient was eventually discharged three weeks after the primary event. At the six month follow-up, the patient had made a very good recovery and returned to full activities. The aortic dissection was not visible anymore in imaging but there was a recurrence of the previous coiled Acom aneurysm due to coil compaction. Thus, a new embolisation procedure with platinum coils was performed to treat this aneurysm

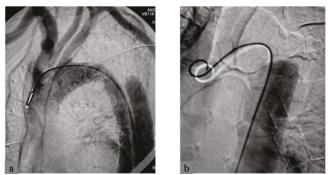

Figure 3. Aortogram showing the dissected segment of the descending aorta distal to the origin of the left subclavian artery (A). Note the retention of the contrast medium in the dissected segment of the artery (B).

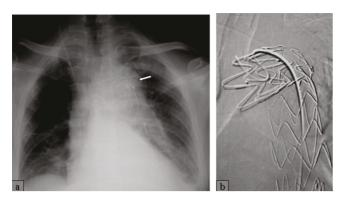

Figure 4. Chest X-ray two weeks after successful aorta stent deployment.

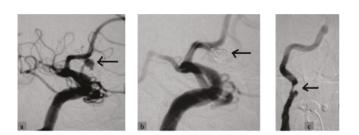

Figure 5. Two weeks later, the Acom aneurysm, was endovascularly treated with platinum coils **(A, B)**. Traumatic dissection of the Rt cervical ICA **(C)** was treated conservatively at that stage.

recurrence. At the same stage, the right CCA dissection aneurysm was endovascularly treated using platinum coils, as it showed no signs of regression [2,3].

Discussion

Acute traumatic injury of the thoracic aorta is a relatively common injury of deceleration accidents, usually highspeed motor vehicle accidents [3] that still remains highly lethal [1,4]. As a consequence of major car crashes, thoracic aortic ruptures occur in 10 to 30% of multiply injured patients [5]. They represent the second most common cause of death after trauma, following only the head injuries [6]. Only 15% of these patients reach the hospital alive and their management is further complicated by other lesions in the skeletal and visceral organs with significant difficulties in their diagnosis [7]. Frequently, these patients have also multiple other severe injuries [1,8,9] which may draw the main attention of the involved physicians in an Accident and Emergency unit, causing a delay in the diagnosis and treatment of posttraumatic aortic dissections. Early diagnosis of dissection is difficult as it mainly relies on high index of suspicion based on the mechanism of the injury. Furthermore, clinical signs are not sensitive or specific and chest X-rays

may not identify the problem in a high number of multiply injured patients [10]. Before hospital admission, the primary cause of death is hemorrhage, and only a small percentage of patients who actually receive medical attention survive [11,12]. The most important factor to successful hospital management of these victims is early diagnosis by using multislice CT and appropriate urgent treatment that may lead up to 80% of survival [8,13]. In our case, the situation was even more complicated. The cause of the road accident and subsequent patient injury was an episode of subarachnoid hemorrhage due to the rupture of a cerebral aneurysm. As the brain CT was misdiagnosed, a supposed brain injury attracted the main attention and the co-existent aortic dissection was undetected. When the correct diagnosis of aneurismal subarachnoid hemorrhage was made, the interest was even more concentrated on the possible brain lesion, which also required an urgent treatment. It is well known that a ruptured intracranial aneurysm has a high risk of rebleeding; this risk is higher immediately after the first event (30% during the first three weeks) carrying also an extremely high mortality rate (50%) [14]. The aorta is the largest arterial vessel of the body and injuries that may lead to its rupture (i.e. aortic dissection) are potentially life threatening [1,12,8,13,15]. Aortic dissections are usually classified - for treatment purposes - as those involving the ascending aorta (i.e. type A dissections), which are usually managed surgically [6] and type B traumatic dissections which are usually managed with endoluminal aortic stents [9,16]. Traumatic aortic rupture commonly follows an anterio-posterior thoracic injury, with 60% occurring just distal to the origin of the left subclavian artery (as in our case) and less frequently (25%) at the ascending aorta [15]. Treatment options in these high risk injuries include either open surgical or endovascular repair [3]. Endovascular treatment of thoracic aortic diseases, even in the acute phase, may represent an alternative valid option with a low mortality rate and an excellent outcome [8,9,13,17]. This has been also proved in our case. Following the repair of the aortic dissection, it was then safe to secure the intracranial aneurysm by endovascular treatment with platinum coils. Two main pitfalls can be noted in the management of this patient. Both of them have to do with misinterpretation of the patient history, clinical examination and radiological investigation. The first was the misdiagnosis of posttraumatic instead of aneurismal subarachnoid hemorrhage, which was the actual cause of the accident. This was due to the inability of the patient to describe the event due to retrograde posttraumatic amnesia as well as due to the inexperience of the admitting physician to identify the hinds of the brain CT scan indicating the aneurismal origin of the subarachnoid hemorrhage. The second was the underestimation of the chest injury, regarding either the clinical signs or the chest X-rays. It is reported that 65% of chest

trauma in multiple injured patients may be overlooked in plain chest X-rays [18]. Similarly in our case, retrospective review of the patient's chest X-rays identified widened superior mediastinum as well as descending aorta, both findings highly suspicious of an aortic dissection, especially in relation to the clinical finding of chest bruise [19].

Conclusion

The present case report underlines the major importance of the correct interpretation of all the available information and data (trauma history, physical examination, radiological investigation) regarding multiple-injured patients. A systemic process to this particular type of patients is extremely valuable. Early diagnosis of an aortic dissection in a multiply injured patient is often difficult but also particularly important for the final outcome. The early identification of all the possible injuries and their thorough clinical and radiological investigation are of paramount importance for an effective treatment approach and a favorable clinical outcome.

List of abbreviations

SAH, Subarachnoid hemorrhage; CCA, Common carotid artery; CT, Computed tomography.

Consent

Written informed consent was obtained from the relatives for publication of this case report and accompanying images. A copy of the written consent is available for review by the Editor-in-Chief of this journal.

Competing interests

The authors declare that they have no competing interests.

Authors' contributions

APM: main author and assistant surgeon in the brain aneurysm embolisation procedures. JC: Senior anaesthetist in the patient's procedures. EK: review of the literature. FT: major contributor in writing the patient's data. EL: interpretation of the data between the different departments and subspecialties. RU: Senior Cardiologist and operator in the aorta endovascular stent procedure RS: Senior Neurosurgeon on patient admission. JVB: Senior endovascular surgeon in the brain embolisation procedures.

References

- Liener UC, Sauerland S, Knoferl MW, Bartl C, Riepl C, Kinzl L, Gebhard F: Emergency surgery for chest injuries in the multiply injured: A systematic review. Unfallchirurg 2006, 109:447-452
- Hughes KM, Collier B, Greene KA, Kurek S: Traumatic carotid 2. artery dissection: a significant incidental finding. Am Surg 2000, 66:1023-1027
- Butterworth RJ, Thomas DJ, Wolfe JH, Mansfield AO, Al-Kutoubi A: 3. Endovascular treatment of carotid dissecting aneurysms. Cerebrovascular Dis 1999, 9:241-247.

- Miura H, Taira O, Hiraguri S, Uchida O, Hagiwara M, Ikeda T, Kato H: 4 Blunt thoracic injury. |pn | Thorac Cardiovasc Surg 1998, 46:556-560.
- 5 Zoffoli G, Saccani S, Larini P, Colli A, Gherli T: Endovascular Treatment of Traumatic Aortic Dissection and Innominate Artery Pseudoaneurysm. Journal of Trauma 2006, 61:447-450.
- Smith RS, Chang FC: Traumatic rupture of the aorta: still a 6. lethal injury. Am J Surg 1986, 152:660. Parmley LF, Mattingly TW, Manion WC et al.: Nonpenetrating
- 7. traumatic injury of the aorta. Circulation 1958, 17:1086-1101.
- 8. Kodali S, Jamieson WR, Leia-Stephens M, Miyagishima RT, Janusz MT, Tyers GF: Traumatic rupture of the thoracic aorta. A 20-year review: 1969-1989. Circulation 1991, 84:540-546.
- 9. Stamenkovic SA, Taylor PR, Reidy J, Roxburgh JC: Emergency endovascular stent grafting of a traumatic thoracic aortic dissection. Int J Clin Pract 2004, 58:1165-1167.
- 10. Trupka A, Kierse R, Waydhas C, Nast-Kolb D, Blahs U, Schweiberer L, Pfeifer KJ: Shock room diagnosis in polytrauma. Value of thoracic CT. Unfallchirurg 1997, 100:469-476.
- 11. Hemmila MR, Hirschl RB, Teitelbaum DH et al.: Thracheobronchial avulsion and associated innominate artery injury in blunt trauma: case report and literature review. | Trauma 1999, 46:505-512.
- 12. Weiman DS, McCoy DW, Haan CK et al.: Blunt injuries of the brachiocephalic artery. Am Surg 1998, 64:383-387.
- Bingol H, Iyem H, Akay HT, Ustunsoz B, Bolcal C, Ugurer S, Sirin G, 13 Demirkilic U, Tatar H: Endovascular repair in management of thoracic aortic aneurysms. Int | Cardiovasc Imaging 2006, 23:53-59 [Epub ahead of print].
- 14 Kassell NF, Torner IC, Haley EC, Jane JA, Adams HP, Kongable GL: The international cooperative study on the timing of aneurysm surgery, part I. Journal of Neurosurgery 1990, 73:18-36. 15. Chinthamuneedi M: Diseases of the aorta in the critically ill. Crit
- Care Resusc 2000, 2:117-124.
- 16 Bortone AS, De Cillis E, D'Agostino D, de Luca Tupputi Schinosa L: Endovascular treatment of thoracic aortic disease: four years of experience. Circulation 2004, 110(11 Suppl 1):Il262-Il267.
- Destrieux-Garnier L, Haulon S, Willoteaux S, Decoene C, Mounier-Vehier C, Halna P, Gaudric J, Modine T, Beregi JP, Koussa ML: Midterm results of endoluminal stent grafting of the thoracic aorta. Vascular 2004, 12:179-185.
- 18. Jagannath AS, Sos TA, Lockhart SH, Saddekni S, Sniderman KW: Aortic dissection: a statistical analysis of the usefulness of plain chest radiographic findings. A/R Am / Roentgenol 1986, **147:**123-1126.
- 19. Schumacher KA, Trost W, Bargon G: Value of the normal chest x-ray in the anamnestic and clinical suspicion of traumatic aortic rupture. Rofo 1983, 138:28-32.