

Case Report

Open Access

## Ectopic posterior mediastinal thyroid: a case report

Sami Karapolat\*<sup>1</sup> and Ismet Bulut<sup>2</sup>

Address: <sup>1</sup>Department of Thoracic Surgery, State Hospital, Bitlis, Turkey and <sup>2</sup>Department of Chest Diseases, State Hospital, Bitlis, Turkey

Email: Sami Karapolat\* - samikarapolat@yahoo.com; Ismet Bulut - ismetbul@hotmail.com

\* Corresponding author

Published: 21 July 2008

Received: 1 July 2008

Cases Journal 2008, 1:53 doi:10.1186/1757-1626-1-53

Accepted: 21 July 2008

This article is available from: <http://www.casesjournal.com/content/1/1/53>

© 2008 Karapolat and Bulut; licensee BioMed Central Ltd.

This is an Open Access article distributed under the terms of the Creative Commons Attribution License (<http://creativecommons.org/licenses/by/2.0>), which permits unrestricted use, distribution, and reproduction in any medium, provided the original work is properly cited.

### Abstract

**Background:** Posterior mediastinum is a very rare site of ectopic thyroid and such cases are usually identified incidentally by radiography.

**Case presentation:** A 74 year-old Caucasian male was operated for a mass located in the right posterior mediastinum. Diagnosis of thyroid tissue was confirmed intra-operatively by frozen section and the mass was resected totally. He is well without any problems for 1 year after operation.

**Conclusion:** Surgical resection may deliver a cure for ectopic posterior mediastinal thyroid and offers good prospects for prognosis.

### Introduction

Ectopic posterior mediastinal thyroid is a rare clinical entity. It comprises some 1% of all mediastinal tumors [1]. Because of silent clinical findings, it is difficult to diagnose clinically. Therefore, they remain asymptomatic for many years, until the mass becomes larger in size. The purpose of this paper was to report this case of ectopic thyroid because of its rarity.

### Case Report

A 74 year-old Caucasian male was admitted to our hospital for medical treatment of severe peripheral arterial disease. A chest pain developed during this time prompted us to conduct laboratory tests. A chest roentgenogram revealed enlargement of the superior mediastinum. In thoracic computed tomography; a homogeneous mass with well-defined borders, measuring 5 × 5 cm, and compressing the trachea was identified in the right posterior mediastinum (Figure 1). The laboratory data including thyroid function tests were within the normal limits. In bronchoscopy, there was no evidence of any endobron-

chial lesion. Transbronchial fine needle aspiration biopsy was tried but it was unsuccessful.

We performed a right thoracotomy and observed a solid mass located in the superior aspect of the right pulmonary hilus (Figure 2). After opening the mediastinal pleura, intrathoracic vessels supplying the mass on its inferior surface was ligated. A biopsy was taken from the mass and sent for frozen section. Histopathological examination revealed thyroid tissue. The mass was resected totally.

Postoperative pathological examination confirmed previous diagnosis and reported a follicular structure separated into nodules, with cubic epithelium, and whose lumens were filled with colloid (Figure 3). The patient was discharged after recovery on the day 6 of surgery. He was doing well at the 1 year follow-up visit.

### Discussion

Neurogenic tumors, Castleman disease, bronchogenic cysts, Bochdalek's hernia and mesenchymal tumors com-

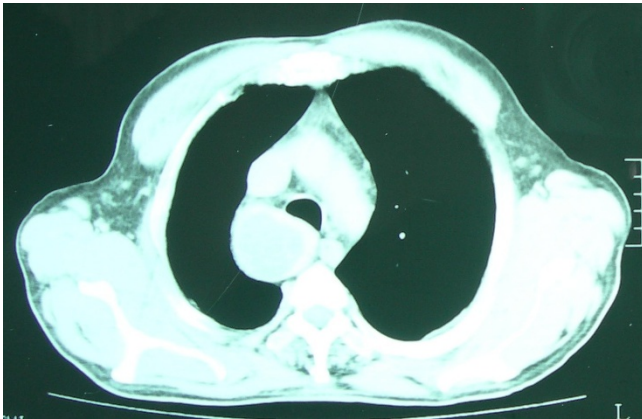

**Figure 1**  
**Computed tomographic scan reveals a well-encapsulated mass located at the right posterior mediastinum.**

prise a great proportion of masses localized in the posterior mediastinum. Though seen rarely, ectopic posterior mediastinal thyroid should also be included in diagnostic possibilities.

It is a benign condition and localized either retrotracheally or retrosophageally. In general, it occurs due to descent of a posterolaterally enlarging inferior pole of the thyroid gland. There may be a displacement in thyroid tissue due to their connection with these during the migration of large vessels in embryogenesis [2].

Ectopic posterior mediastinal thyroid is often asymptomatic. Patients are usually euthyroid. However, symptoms related to the compression on adjacent organs, cough, dyspnea, wheezing, dysphagia, and obstruction of the superior vena cava may be seen. Occasionally, acute



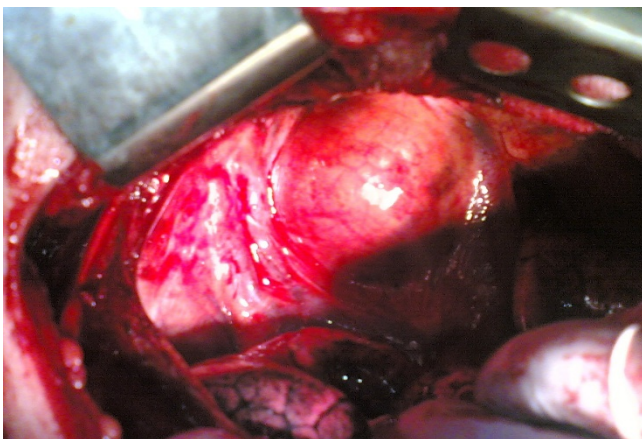

**Figure 2**  
**Perioperative view of the mass.**



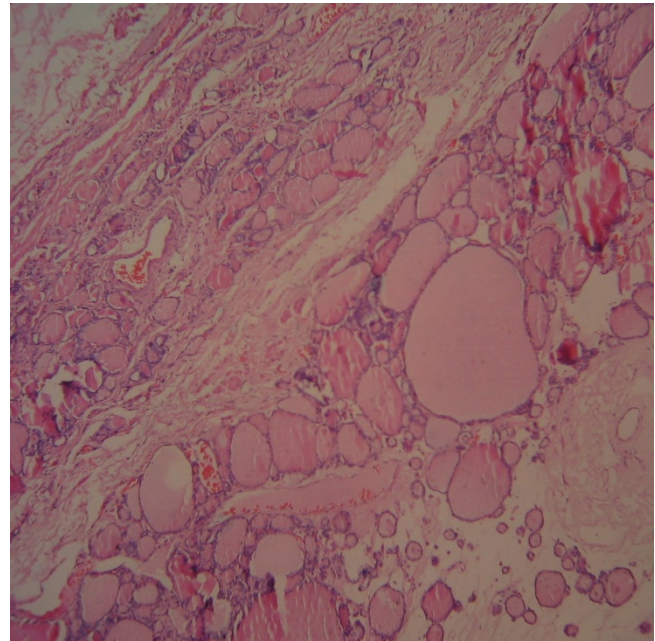

**Figure 3**  
**Histologically, the lesion was diagnosed as thyroid tissue. (Hematoxylin & Eosin stain, original magnification × 200).**

tracheal obstruction and severe respiratory failure may be observed [3]. It is usually diagnosed incidentally during radiological procedures performed for other reasons, as in our case.

True malignant transformation in ectopic thyroid tissue is extremely rare [4]. Nevertheless, these masses should be resected surgically due to the risks of malignant transformation, progressive enlargement, hemorrhage within the mass causing respiratory failure, and compression of neighbouring vital mediastinal organs. In the surgical approach, thoracotomy provides both surgical convenience and allows a complete resection with easy access and better visualization. This is a safe procedure with a very low mortality rate and an acceptable morbidity. Finally, complete resection is necessary for achieving a cure.

It usually gets anomalous blood supply from the major great vessels in thorax, especially from the aorta and may show adhesions to surrounding tissues. Therefore, these arterial structures must be ligated and dissection should be performed carefully not to injure the vital organs such as the trachea and the esophagus. In our case, right recurrent laryngeal nerve was adhered to the mass inferiorly and the mass was removed after the nerve was carefully separated from it. Blunt digital dissection without visual control may damage this nerve neighboring the mass and cause vocal cord paralysis postoperatively.

## Conclusion

Although ectopic posterior mediastinal thyroid is a rare entity, it must be considered in the differential diagnosis of posterior mediastinal masses. Surgery is the treatment of choice and prognosis is excellent following complete resection.

## Consent

Written informed consent was obtained from the patient for the publication of this case report and for the use of images. A copy of the written consent is available for the Editor-in-Chief of this journal.

## Competing interests

The authors declare that they have no competing interests.

## Authors' contributions

SK carried out the operation, and prepared the manuscript. IB carried out the preparation of the figures and finalised the manuscript. All authors read and approved the final manuscript.

## References

1. Sakorafas GH, Vlachos A, Tolumis G, Kassaras GA, Anagnostopoulos GK, Gorgogiannis D: **Ectopic intrathoracic thyroid: case report.** *Mt Sinai J Med* 2004, **71(2)**:131-133.
2. Specker R, Curti G, Muller W, Stulz P: **Intrathoracic goiter—a rare mediastinal tumor.** *Swiss Surg* 2001, **7(3)**:134-138.
3. Ket S, Ozbudak O, Ozdemir T, Dertsiz L: **Acute respiratory failure and tracheal obstruction in patients with posterior giant mediastinal (intrathoracic) goiter.** *Interact Cardiovasc Thorac Surg* 2004, **3(1)**:174-175.
4. Shah BC, Ravichand CS, Juluri S, Agarwal A, Pramesh CS, Mistry RC: **Ectopic thyroid cancer.** *Ann Thorac Cardiovasc Surg* 2007, **13(2)**:122-124.

Publish with **BioMed Central** and every scientist can read your work free of charge

*"BioMed Central will be the most significant development for disseminating the results of biomedical research in our lifetime."*

Sir Paul Nurse, Cancer Research UK

Your research papers will be:

- available free of charge to the entire biomedical community
- peer reviewed and published immediately upon acceptance
- cited in PubMed and archived on PubMed Central
- yours — you keep the copyright

Submit your manuscript here:  
[http://www.biomedcentral.com/info/publishing\\_adv.asp](http://www.biomedcentral.com/info/publishing_adv.asp)

