## **RETRACTION NOTE**

**Open Access** 

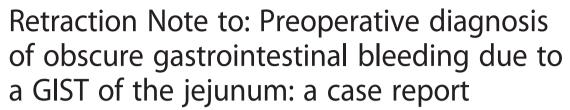



Stavros Gourgiotis<sup>1\*</sup>, Dimitrios Kotoulas<sup>1</sup>, Stavros Aloizos<sup>2</sup>, Aikaterini Kolovou<sup>3</sup>, Nikolaos S. Salemis<sup>1</sup> and Ioannis Kantounakis<sup>3</sup>

## **Retraction note**

This article [1] has been retracted by the publisher because it was republished in the journal [2] due to an error during transfer of the journal between publishers in 2009. BioMed Central apologizes to the authors and readers for this error and for any inconvenience caused.

## Author details

<sup>1</sup>Second Surgical Department, 401 General Army Hospital of Athens. <sup>2</sup>Intensive Care Unit, 401 General Army Hospital of Athens. <sup>3</sup>Radiology Department, 401 General Army Hospital of Athens.

## References

- Gourgiotis S, Kotoulas D, Aloizos S, Kolovou A, Salemis NS, Kantounakis I. Preoperative diagnosis of obscure gastrointestinal bleeding due to a GIST of the jejunum: a case report. Cases J. 2009;2:9088.
- Gourgiotis S, Kotoulas D, Aloizos S, Kolovou A, Salemis NS, Kantounakis I. Preoperative diagnosis of obscure gastrointestinal bleeding due to a GIST of the jejunum: a case report. Cases J. 2009;2:8186.

<sup>&</sup>lt;sup>1</sup>Second Surgical Department, 401 General Army Hospital of Athens Full list of author information is available at the end of the article



<sup>\*</sup> Correspondence: drsgourgiotis@tiscali.co.uk