



Case report

Pneumatocele formation in adult pulmonary tuberculosis during antituberculous chemotherapy: a case report

Liao Wan-Hsiu¹, Lin Sheng-Hsiang^{2*} and Wu Tsu-Tuan²

Addresses: ¹Department of Family Medicine, Taipei County Hospital, Taipei County, Taiwan (R.O.C.)

²Department of Internal Medicine, Taipei County Hospital, Taipei County, Taiwan (R.O.C.)

Email: LWH - liaowh1976@gmail.com; LSH* - linsh01@gmail.com; WTT - 00291@tpch.gov.tw

* Corresponding author

Received: 5 December 2008 Accepted: 19 June 2009 Published: 9 September 2009

Cases Journal 2009, 2:8570 doi: 10.4076/1757-1626-2-8570

This article is available from: <http://casesjournal.com/casesjournal/article/view/8570>

© 2009 Wan-Hsiu et al.; licensee Cases Network Ltd.

This is an Open Access article distributed under the terms of the Creative Commons Attribution License (<http://creativecommons.org/licenses/by/3.0>), which permits unrestricted use, distribution, and reproduction in any medium, provided the original work is properly cited.

Abstract

Introduction: Pulmonary pneumatoceles are thin-walled, air-filled cysts that develop within the lung. Most often, they occur as a sequela to acute pneumonia, commonly caused by *Staphylococcus aureus*, and are found more frequently in infants and young children. Adult tuberculous pulmonary pneumatoceles are seldom reported.

Case presentation: We reported a case of pulmonary tuberculosis with pneumatocele formation after antituberculous treatment. A 41-year-old man presented with fever and productive cough for 3 weeks. Chest X ray revealed cavitary lesions in bilateral upper lobes of the lung. Acid-fast rods were found in sputum and the cultures subsequently yielded *Mycobacterium tuberculosis*. After antituberculous treatment, obvious pneumatocele formation was noted in the right upper lobe.

Conclusion: The formation of pneumatoceles in adult pulmonary tuberculosis can occur before, during or after antituberculous treatment, and the development of complications of pneumatoceles was variable.

Introduction

Pulmonary pneumatoceles are thin-walled, air-filled cysts that develop within the lung. Most often, they occur as a sequela to acute pneumonia, commonly caused by *Staphylococcus aureus* and are found more frequently in infants and young children. Adult tuberculous pulmonary pneumatoceles are seldom reported. In this article, we demonstrated the formation of pneumatoceles during antituberculous chemotherapy in a 41-year-old male with pulmonary tuberculosis.

Case presentation

A 41-year-old Taiwanese man presented with a 3-week history of fever, night sweats, and productive cough. The patient had cerebral palsy and activities of daily living were partially dependent. Bilateral crackles were heard on chest auscultation. His white blood cell count was 4820/mm³ (neutrophil 64.1%, lymphocyte 30.3%). Admission chest radiography (Figure 1) revealed consolidation in bilateral upper lobes of the lung with multiple cavities and non-cavitory disease in the right middle lobe. Acid-fast rods

were found in sputum and the cultures subsequently yielded *Mycobacterium tuberculosis*. He received antituberculous chemotherapy (isoniazid, ethambutol, rifampicin and pyrazinamide for 2 months followed by isoniazid, ethambutol, and rifampicin). During the course of his illness, he was mechanically ventilated for 2 months and received tracheostomy. The patient recovered gradually and was discharged from hospital. A follow-up film 3 months later (Figure 2) showed the right upper lobe opacity had been replaced by multiple thin-walled cystic lesions (arrowheads) measuring greater than 4 cm in diameter. Since no bulla was noted in the initial images, the radiographic findings were compatible with a diagnosis of tuberculous pneumatocele. Finally, he received 9 months of antituberculous chemotherapy and there was no evidence of recurrence in one-year follow up.

Discussion

Pulmonary pneumatoceles are air collections in the interstitium of the lung. Mostly, they occur as a sequela to acute bacterial pneumonia, reported as *Staphylococcus aureus* [1], *Streptococcus pneumoniae* [2], *Proteus mirabilis* [3], *Escherichia coli* [4], or *Acinetobacter calcoaceticus* [5].



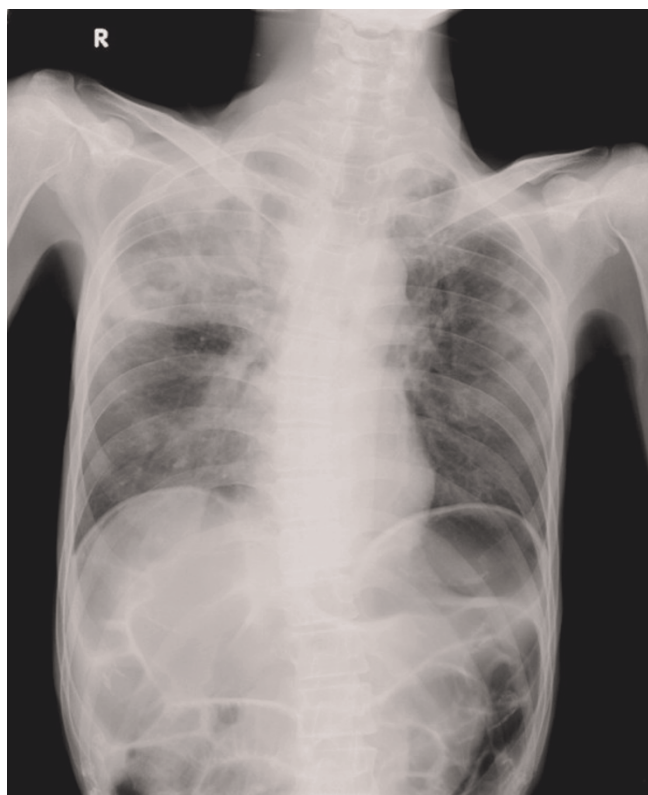

Figure 1. Chest radiograph at initial showing consolidation in bilateral upper lobes of the lung with multiple cavities and non-cavitary disease in the right middle lobe.



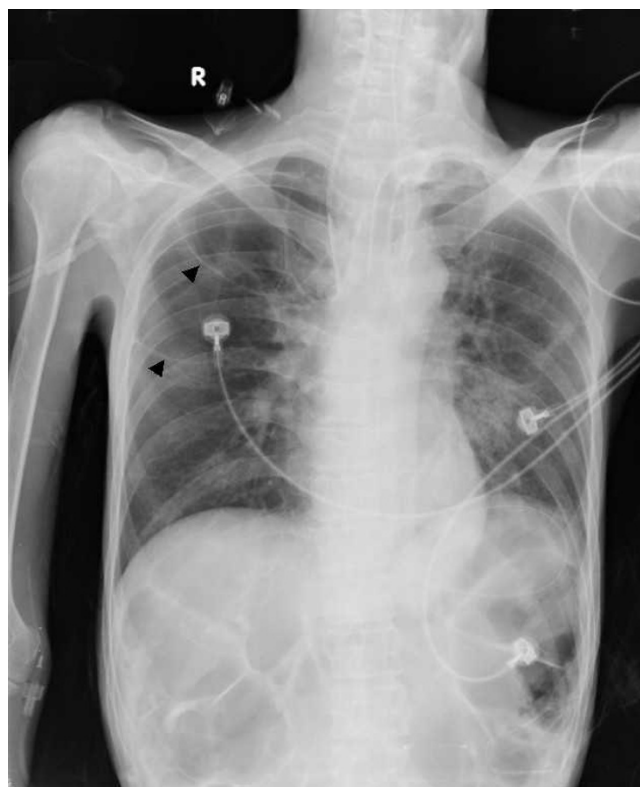

Figure 2. Chest radiograph at 3-month showing right upper lobe opacity replaced by multiple thin-walled cystic lesions (arrowheads) measuring greater than 4 cm in diameter.

Noninfectious etiologies include hydrocarbon ingestion, trauma, and secondary to positive pressure ventilation. Pneumatocele formation in adult pulmonary tuberculosis had been seldom reported [6,7]. In the report by Duttaroy et al. [6], tuberculous pulmonary pneumatocele communicating extrathoracically was recognized initially and the patient showed a remarkable clinical and radiological improvement after 8 weeks of antituberculous treatment. In the report by Long et al. [7], pneumatocele formation was noted following fully treated tuberculosis. In our patient, the pneumatoceles developed during antituberculous treatment without complication and our Medline research had not allowed us to identify any such cases in adult patients.

Conclusion

Therefore, the formation of pneumatocele in adult pulmonary tuberculosis can occur before, during or after antituberculous treatment and the development of complications of pneumatoceles was variable.

Consent

A fully informed written consent was obtained from the patient family for the publication of this case and

accompanying images. A copy of the written consent is available for review by the Editor-in-Chief of this journal.

Competing interests

The authors declare that they have no competing interests.

Authors' contributions

LWH, LSH and WTT have made significant contributions by making diagnosis and intellectual input in the case and writing the manuscript.

References

1. Caksen H, Oztürk MK, Uzüm K, Yüksel S, Ustünbaş HB: **Pulmonary complications in patients with staphylococcal sepsis.** *Pediatr Int* 2000, **42**:268-271.
2. McGarry T, Giosa R, Rohman M, Huang CT: **Pneumatocele formation in adult pneumonia.** *Chest* 1987, **92**:717-720.
3. Lysy J, Werczberger A, Globus M, Chowers I: **Pneumatocele formation in a patient with Proteus mirabilis pneumonia.** *Postgrad Med J* 1985, **61**:255-257.
4. Colling J, Allaouchiche B, Floccard B, Pilleul F, Monneuse O, Tissot E: **Pneumatocele formation in adult Escherichia coli pneumonia revealed by pneumothorax.** *J Infect* 2005, **51**:E109-E111.
5. Hunt JP, Buechter KJ, Fakhry SM: **Acinetobacter calcoaceticus pneumonia and the formation of pneumatoceles.** *J Trauma* 2000, **48**:964-970.
6. Duttaroy DD, Jagtap J, Bansal U, Duttaroy B: **Tuberculous pulmonary pneumatocele communicating extrathoracically.** *Thorax* 2006, **61**:738.
7. Long R, Maycher B: **Check-valve pneumatocele formation following fully treated tuberculosis: case report.** *Can Assoc Radiol J* 1998, **49**:197-199.

Do you have a case to share?

Submit your case report today

- Rapid peer review
- Fast publication
- PubMed indexing
- Inclusion in Cases Database

Any patient, any case, can teach us something



**CASES
NETWORK**

www.casesnetwork.com