



Case report

Uncommon synchronous histopathological features of a radicular cyst: a case report

Panagiotis Kafas¹*, Sotirios Kalfas², Tahwinder Upile³ and Waseem Jerjes^{3,4,5}

Addresses: ¹Department of Oral Surgery and Radiology, School of Dentistry, Aristotle University, Thessalonica, Greece

Email: PK* - pankafas@yahoo.com; SK - kalfas@dent.auth.gr; TU - mrtupile@yahoo.com; WJ - waseem_wk1@yahoo.co.uk

Received: 8 January 2009 Accepted: 20 July 2009 Published: 25 August 2009

Cases Journal 2009, 2:9067 doi: 10.4076/1757-1626-2-9067

This article is available from: http://casesjournal.com/casesjournal/article/view/9067

© 2009 Kafas et al.; licensee Cases Network Ltd.

This is an Open Access article distributed under the terms of the Creative Commons Attribution License (http://creativecommons.org/licenses/by/3.0), which permits unrestricted use, distribution, and reproduction in any medium, provided the original work is properly cited.

Abstract

Radicular cysts are the most common inflammatory odontogenic cystic lesions. It originates from epithelial residues in periodontal ligaments secondary to inflammation. The pathogenesis involves the activation of epithelial cell rests of Malaseez after physical, chemical or bacterial injury. Microscopically, the cyst is thin with smooth or corrugated inner surface. The most common epithelial lining is stratified squamous; with Rushton's hyaline bodies in 10% of the reported cases. Slow accumulation and deposition of cholesterol during the inflammatory process leads to the formation of "clefts" with acute and chronic inflammatory cells in the proliferating epithelium and connective tissue, respectively. The presence of hemosiderin usually indicates a previous microhemorrhage event. While the presence of lipid-laden macrophages or foam cells indicate the presence of cholesterol-removing mechanism from the lesion. We report a rare case of 38-year-old Mediterranean female presented with throbbing right maxillary pain. The diagnosis of radicular cyst was confirmed by the presence of atrophic non-keratinized stratified squamous epithelium. The radicular cyst was associated with hemosiderin, foam cells, subepithelial fibrosis and root canal dystrophic calcification. They represent uncommon synchronous histopathological features.

Introduction

Radicular cysts are the most common inflammatory odontogenic cystic lesions. It originates from epithelial residues in periodontal ligaments secondary to inflammation. Commonly found at root apices of involved teeth or lateral to the root. These cysts may persist even after removal of the problematic tooth; hence called residual cysts [1-3].

Nearly two thirds of the reported cases were in males in the 4th & 5th decades of life. All teeth-baring areas are susceptible to radicular cyst formation; but more than half of the reported cases were in the maxillary anterior segment [1-3].

Most of the small radicular cysts are asymptomatic and usually discovered during routine dental screening. Larger

²Department of Preventive Dentistry, Periodontology and Implant Biology, School of Dentistry, Aristotle University, Thessalonica, Greece

³Department of Surgery, University College London Medical School, UK

⁴Unit of Oral and Maxillofacial Surgery, UCL Eastman Dental Institute, UK

⁵Head and Neck Centre, University College London Hospital, UK

^{*} Corresponding author

cysts cause swelling and bony expansion followed by erosion and fluctuation of the overlying soft tissue; this is usually associated with pain and infection with a discharging sinus. Radiographically, they appear as round or ovoid radiolucent areas surrounded by a narrow radio-opaque margin, extending from the lamina dura of the involved tooth [1-3].

The pathogenesis involves the activation of epithelial cell rests of Malassez after physical, chemical or bacterial injury. Three phases of cystic formation has been described: initiation, cyst formation and cyst enlargement [1-3]. This condition is always found to be associated with difficult mechanical and chemical endodontic procedures due to blockage of the root canal [4]. Reactionary dentine may induce production of calcified tissues in order to protect vitality of the tooth [5]. But in case of chronic irritation, direct microorganism invasion leads to pulp necrosis. Actinomyces is the most commonly occurring organism in an infected radicular cyst [1-3].

Histopathologically, the cyst is thin with smooth or corrugated inner surface. The most common epithelial lining is stratified squamous; with Rushton's hyaline bodies in 10% of the reported cases. Slow accumulation and deposition of cholesterol during the inflammatory process leads to the formation of "clefts" with acute and chronic inflammatory cells in the proliferating epithelium and connective tissue, respectively. The fibrous capsule is composed mainly of condensed parallel bundles of collagen fibres peripherally and a loose connective tissue adjacent to epithelial lining. Other reported structures include satellite microcysts, calcifications, mast cells and remnants of odontogenic epithelium [1-3]. The process of haem catabolism may be considered as an appropriate host response; where lysosomes deform the structure of haem into catabolic subparts [6]. The presence of hemosiderin usually indicates a previous micro-hemorrhage event. While the presence of lipid-laden macrophages or foam cells indicate the presence of cholesterol-removing mechanism from the lesion [7]. This mechanism has been described in atherosclerotic patients suffering from ischaemic heart disease [8], but has not been evaluated in radicular cyst lamina propria.

We report a rare case of radicular cyst associated with hemosiderin, foam cells, subepithelial fibrosis and root canal dystrophic calcification.

Case presentation

A 38-year-old Mediterranean female presented with throbbing right maxillary pain. Clinical examination revealed the presence of oral fistula in the upper right lateral incisor area. The tooth was severely decayed (unrestorable) and tender to percussion. The patient reported remarkable medical history and no allergies.

Radiological evaluation revealed a periapical radiolucent lesion of upper right lateral incisor (Figure 1). Surgical extraction and enucleation of the cyst took place under local anesthesia. The cyst measured 6 mm in diameter.

Histopathological processing involved the immersion of the specimen in buffered formalin for 24 hours, followed by decalcification in EDTA (for hard tissue processing). A microtome was used to cut the specimen into 5 μ m blocks and the paraffin sections were stained with hematoxylin and eosin (H&E) prior to histopathological examination.

The diagnosis of radicular cyst was confirmed by the presence of atrophic non-keratinized stratified squamous epithelium. In the lamina propria, an oval fibrotic island was observed centrally, which was surrounded by multiple inflammatory cells (Figure 2). In other areas lipid-laden macrophages expressed the presence of foam cells (Figure 3).

The decalcified tooth sections showed the presence of dystrophic calcification into the canal with peripheral reactionary dentin against the root (Figure 4). The apical part was obstructed due to excessive formation of reactionary dentin. Bacterial clouds were identified with necrotic organic contents and possible haem catabolism. The bacterial invasion of dentinal tubules was a common pattern. Also, foam cells, fibrosis and topical hemosiderin

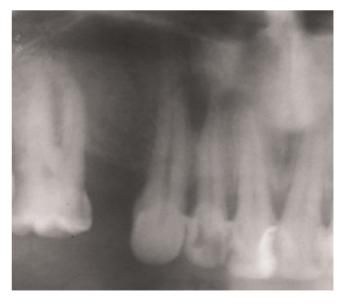

Figure 1. Dental panoramic tomography showing periapical lesion associated with upper right lateral incisor.

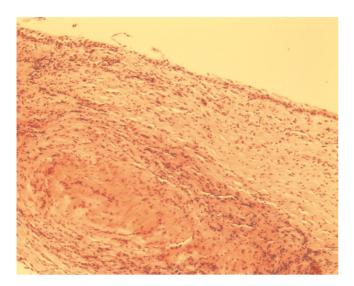

Figure 2. Subepithelial fibrosis of radicular cyst surrounded by multiple inflammatory cells (H&E ×10).

pigmentation (Figure 5) were identified in the chorium of the radicular cyst.

Discussion

Radicular cysts are common osseo-destructive jaw lesions. Uncommon microscopical features of radicular cysts include subepithelial fibrosis, topical hemosiderosis and lipid-laden macrophages in association with a root canal dystrophic calcification.

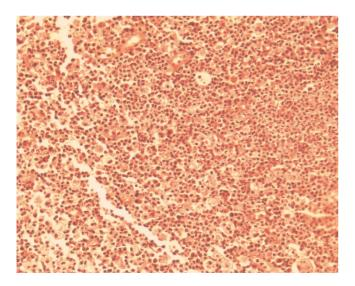

Figure 3. Lipid-laden macrophages or foam cells expanded in size due to engulfment of necrotic lipid debris. The presence of PMN's indicates the possible acute exacerbation of the lesion (H&E ×10).

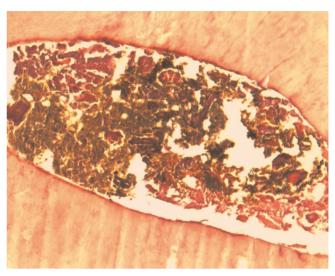

Figure 4. Liquefaction areas of necrosis due to dystrophic calcification of the obstructed root canal contents. The brownish material may be a complex of bacterial clouds, necrotic organic content and haem catabolic products (H&E ×20).

Root canal dystrophic calcification in aggressive forms may cause obliteration of the root canal apex [9]. In most of the cases, liquefaction foci can be identified in the canal or overlying the dentin. The presence of liquefaction products in the canal indicates chronicity as these are usually produced from the detachment of the peripheral dentin. This condition is very difficult to treat by conventional methods (i.e. lege artis endodontic

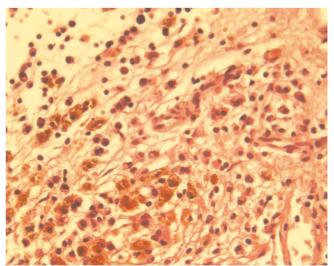

Figure 5. Topical hemosiderin pigmentation of the chorium expressed the catabolism of haemoglobin structure due to micro-hemorrhages (H&E ×20).

treatment). Surgical excision of the periapical lesion followed by apicectomy is considered to be the treatment of choice.

Lipid-laden macrophages or foam cells are derived from the monocyte system and take part in removing the necrotic tissue [7]. The phagocytosis of the lipid debris induces microscopic expansion of the macrophages; this usually appear as parenchymal round or oval empty spaces [10]. This host-defense mechanism shows the difficulty in digesting lipids. The presence of neutrophils (PMN's) may be indicative of the current symptoms. Acute exacerbation of a radicular cyst may be characterized by plethora of PMN's in the field of chronicity.

Another form of chronic irritability may be identified by the presence of subepithelial fibrosis. This is clearly associated with fibroblast stimulation creating fibrotic islands in the chorium [11]. This appears as scar tissue formation when there is inability of the host-defense mechanism to restore physiological function. Therefore subepithelial scar formation is a process of chronically destructive stimuli.

Other rare forms of chronicity may be the hemosiderin pigmentation which is related to the deposition of endogenous catabolic products. In cases where hemosiderin is found in multiple internal organs, the term "systemic hemosiderosis" seems to be more appropriate. The hemosiderin pigmentation indicates the presence of many micro-hemorrhages in the lamina propria. Cells of the defense mechanism (i.e. macrophages) react at the site of erythrocyte degradation; this starts "phagocytosis" [6]. Hemosiderin excess may be observed on light microscopy especially if Prussian-blue is used in histopathological staining [12]. In our case, H&E stain was used to investigate the presence of this catabolic pigmentation.

This case report described the association of pulp dystrophic calcification with subepithelial fibrosis, lipid laden macrophages and hemosiderin pigments on the chorium of a radicular cyst. In conclusion, the synchronous existence of these pathological features in a radicular cyst may indicate the development of chronic irritation in periodontal tissues by the root canal microbial proliferation.

Abbreviations

EDTA, ethylenediaminetetraacetic acid; H&E, hematoxylin & eosin; PMN's, polymorphonuclear neutrophils.

Consent

"Written informed consent was obtained from the patient for publication of this case report and accompanying images. A copy of the written consent is available for review by the Editor-in-Chief of this journal."

Competing interests

The author(s) declare that they have no competing interests.

Authors' contributions

PK, SK, WJ, TU were major contributors in assessing the case data, reviewing and writing the manuscript. All authors read and approved the final manuscript.

References

- Mosqueda-Taylor A, Irigoyen-Camacho ME, Diaz-Franco MA, Torres-Tejero MA: Odontogenic cysts. Analysis of 856 cases. Med Oral 2002. 7:89-96
- Nair PN, Henry S, Cano V, Vera J: Microbial status of apical root canal system of human mandibular first molars with primary apical periodontitis after "one-visit" endodontic treatment. Oral Surg Oral Med Oral Pathol Oral Radiol Endo 2005, 99:231-252.
- Gopikrishna V, Parameswaran A, Kandaswamy D: Criteria for management of calcific metamorphosis: review with a case report. Indian | Dent Res 2004, 15:54-57.
- Shuler SE, Howell BT, Green DB: Unusual pattern of pulp canal obliteration following luxation injury. J Endod 1994, 20:460-462.
- Lee YL, Liu J, Clarkson BH, Lin CP, Godovikova V, Ritchie HH: Dentin-pulp complex responses to carious lesions. Caries Res 2006. 40:256-264.
- Takami M: Catabolism of heme moiety of haemoglobin haptoglobin in rat liver cells in vivo. J Biol Chem 1993, 268:20335-20342.
- Kruth HS: Macrophage foam cells and atherosclerosis. Front Biosci 2001. 6:429-455.
- Kolodgie FD, Burke AP, Nakazawa G, Cheng Q, Xu X, Virmani R: Free cholesterol in atherosclerotic plaques: where does it come from? Curr Opin Lipidol 2007, 18:500-507.
- Ngeow WC, Thong YL: Gaining access through a calcified pulp chamber: a clinical challenge. Int Endod J 1998, 31:367-371.
- Schrijvers DM, De Meyer GR, Herman AG, Martinet W: Phagocytosis in atherosclerosis: Molecular mechanisms and implications for plaque progression and stability. Cardiovasc Res 2007, 73:470-480.
- Toida M, Tsai CS, Okumura Y, Tatematsu N, Oka N: Distribution of factor XIIIa-containing cells and collagenous components in radicular cysts: histochemic and immunohistochemic studies. J Oral Pathol Med 1990, 19:155-159.
- Soames JV, Southam JC: Cysts of the jaws and oral soft tissues. In Oral Pathology. 3rd edition. Edited by Soames JV, Southam JC. Oxford: Oxford University Press; 1999:73-92.