



# Case report

# Perforated caecal diverticulitis mimicking an acute appendicitis: a case report

Lamia Malek<sup>1</sup>\*, Abdullah Sultan<sup>1</sup>, Mustafa Abbas<sup>1</sup> and Nasser Al-Awadhi<sup>2</sup>

Addresses: <sup>1</sup>Department of Surgery, Farwaniah Hospital, Farwaniah, Al-Jabriah, 718, 46308, Kuwait <sup>2</sup>Department of Pathology, Farwaniah Hospital, Farwaniah, Al-Jabriah, 718, 46308, Kuwait

Email: LM\* - lammia99@hotmail.com; AS - surgeo25@hotmail.com; MA - Mustafa\_abbas@hotmail.com; NAA - naser99@gmail.com

\* Corresponding author

Received: 21 May 2009 Accepted: 20 August 2009 Published: 9 September 2009

Cases Journal 2009, 2:7901 doi: 10.4076/1757-1626-2-7901

This article is available from: http://casesjournal.com/casesjournal/article/view/7901

© 2009 Malek et al.; licensee Cases Network Ltd.

This is an Open Access article distributed under the terms of the Creative Commons Attribution License (<a href="http://creativecommons.org/licenses/by/3.0">http://creativecommons.org/licenses/by/3.0</a>), which permits unrestricted use, distribution, and reproduction in any medium, provided the original work is properly cited.

#### **Abstract**

Right iliac fossa pain, nausea and vomiting in young adults are common symptoms that require careful surgical assessment with acute appendicitis being a common cause. Uncommonly, other conditions can mimic this presentation such as caecal diverticulitis. This condition is often misdiagnosed due to lack of characteristic features and the commonest method of detection is an intraoperative one. Hereby, we describe a rare case of right iliac fossa pain in a 34-year-old female which mimicked an acute appendicitis. The ability to recognize such condition is vital as its management is different and worse outcome can be prevented by earlier detection and proper management.

#### Introduction

Right iliac fossa pain is a common symptom of acute appendicitis, especially in young patients. However, in rare cases it can reflect other pathology which is easy to miss-diagnose. Here, we report a case of caecal diverticulitis in a young female that mimicked appendicitis. The ability to recognize such condition is vital as the management is different.

### Case presentation

A previously fit and healthy 34-year-old middle eastern Kuwaiti female presented with right lower quadrant pain of four days duration radiating to the back. It was associated with nausea and vomiting. She was a house wife and married with four healthy children. She had a recent urinary tract infection treated with antibiotics. She had an intrauterine contraceptive device (IUCD) and gave

a history of brownish vaginal discharge. There was no family history of relevance. On examination she was febrile (38 degrees Celsius). Her weight was 90 kilograms and her height was 160 cm. Abdominal examination revealed tenderness and guarding in right iliac fossa (RIF) and right lumber region. Her laboratory investigation showed a leucocytosis with normal urine routine microscopy. Her liver function test and C-reactive protein was normal.

Abdominal ultrasound showed a thin rim of free intraabdominal fluid in RIF with no masses or localized collection. A trans-vaginal ultrasound showed normal ovaries with an IUCD in situ. We proceeded with diagnostic laparoscopy which revealed serous collection in the right side of the abdomen with a normal-looking appendix. Her caecum was noted to be inflamed. The procedure was then converted to laparotomy through a lower mid-line incision which revealed an inflamed caecal wall with localized perforation. There were no masses palpable in the lumen. We performed an ileocaecal resection with side to side anastomosis.

Postoperative recovery was smooth with no complications and the patient was discharged home on 6<sup>th</sup> postoperative day. She remained well three months later. Histologically, there was a marked acute inflammatory exudate around the caecum forming an inflammatory mass (Figure 1). A residual diverticulum was seen within the inflammatory mass with pieces of colon contents and fecal material seen within pericolic fat indicating site of perforation (Figure 2). The colon, terminal ileum and appendix were unremarkable.

#### **Discussion**

Caecal diverticulitis is a rare condition with an incidence ranging between 1:50 to 1:300 of that of appendicitis. It is more common in oriental population [1]. It can be classified into two groups: true (or congenital) and false (or acquired). The true diverticulae are believed to arise from a transient out-pouching of the caecum at 6 weeks gestation and contain all layers of the colonic wall. The false diverticulae are similar in nature to the more common sigmoid diverticulae and contain no muscular layer [2].

The pre-operative diagnosis of right sided colonic diverticulitis is very often difficult. However, the condition can

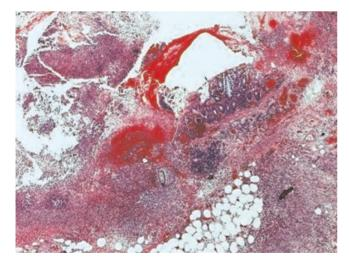

**Figure 1.** Paraffin-embedded and hematoxylin and eosin-stained microscopic sections showed marked acute inflammatory exudates around the caecum forming the mass. Residual diverticulum was seen within the inflammatory exudates (magnification power × 2.5).

be suspected in patients with longer duration of RIF pain, and in those where the pain starts and become localized in RIF [3]. Radiological investigations that might aid in diagnosis are based on ultrasound and computed tomography (CT) scanning. Ultrasound findings that favours the diagnosis include hyperechoic or hypoechoic outpouching of the right colonic wall and localized circumferential colonic wall thickening at the level of diverticulum [4]. Characteristic CT findings include direct visualization of the diverticulum at the level of maximum circumferential wall thickening [4]. However, the correct diagnosis is often only made intraoperatively at the time of surgical exploration. The surgical treatment of caecal diverticulitis is controversial with the options ranging from conservative management with antibiotics alone to an aggressive resection [5]. A diagnostic laparoscopy was performed in our case as it is a routine procedure done in our hospital for females with right iliac fossa pain. The appendix was normal and the caecum was inflamed. If an inflamed caecal diverticulum is identified at laparoscopy, this can be managed laparoscopically if the operating surgeon has the required expertise. If not, the surgeon can simply treat with antibiotics alone or converted to an open procedure, as we have done. In our case we have converted to an open procedure to further evaluate the caecum [1]. Intraoperative diagnosis of caecal diverticulitis is not always clear. Correct diagnosis can only be made in 60%-70% of cases. Some authors recommend careful mobilization of the caecum and careful palpation to detect the ostium of the diverticulum [5]. Controversies exist regarding appropriate operative management for right colonic diverticulitis encountered in surgery for presumed appendicitis. Some surgeons advocate surgical resection

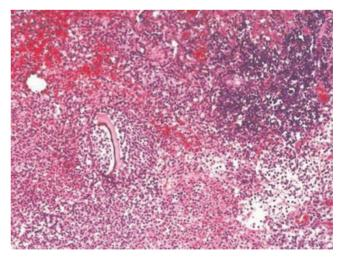

**Figure 2.** Pieces of colon contents with fecal material were also seen within pericolic fat indicating perforation (magnification power × 10).

(as we have done in our case) while others suggest a conservative management. However, In the presence of complications, such as free perforation or localized abscess formation, colectomy should be considered [6].

In conclusion, we hereby present a rare case of caecal diverticulitis that mimicked acute appendicitis. The ability to recognize such condition is vital to dictate the appropriate therapy and prevent a worse clinical outcome.

#### **Abbreviations**

CT, computed tomography; IUCD, intrauterine contraceptive device; RIF, right iliac fossa.

#### Consent

Written informed consent was obtained from the patient for publication of this case report and accompanying images. A copy of the written consent is available for review by the Editor-in-Chief of this journal.

## **Competing interests**

The authors declare that they have no competing interests.

#### **Authors' contributions**

LM wrote the initial manuscript. MA and NAA were major contributors in the writing of the manuscript. AS and LM conducted the literature review in this paper and edited the paper. All authors read and approved the final manuscript.

## Reference

- Conolly D, McGookin R, Gidwai A, Brown MG: Inflamed solitary caecal diverticulum- it is not appendicitis, what should I do? Ann R Coll Surg Engl 2006, 88:672-674.
- Lane JS, Sarker R, Schmit PJ, Chandler CF, Thompson JE: Surgical approach to caecal diverticulitis. J Am Coll Surg 1999, 188:629-634.
- Grifffith EA, Date RS: Acute presentation of a solitary caecal diverticulum: a case report. | Med Case Reports 2007, 1:129.
- Oudenhoven LF, Koumans RK, Puylaert JB: Right colonic diverticulitis: US and CT findings- new insights about frequency and natural history. Radiology 1998. 208:611-618.
- natural history. Radiology 1998, 208:611-618.

  5. Fang JF, Chen RJ, Lin BC, Hsu YB, Kao JL, Chen MF: Aggressive resection is indicated for caecal diverticulitis. Am J Surg 2003, 185:135-140.
- Yang HR, Huang HH, Wang YC, Hsieh CH, Chang PK, Jeng LB, Chen RJ: Management of right colon diverticulitis: A 10-year experience. World | Surg 2006, 30:1929-1934.

# Do you have a case to share?

Submit your case report today

- Rapid peer review
- Fast publication
- PubMed indexing
- Inclusion in Cases Database

Any patient, any case, can teach us something



www.casesnetwork.com